Today was a curious adventure into my skeletal system



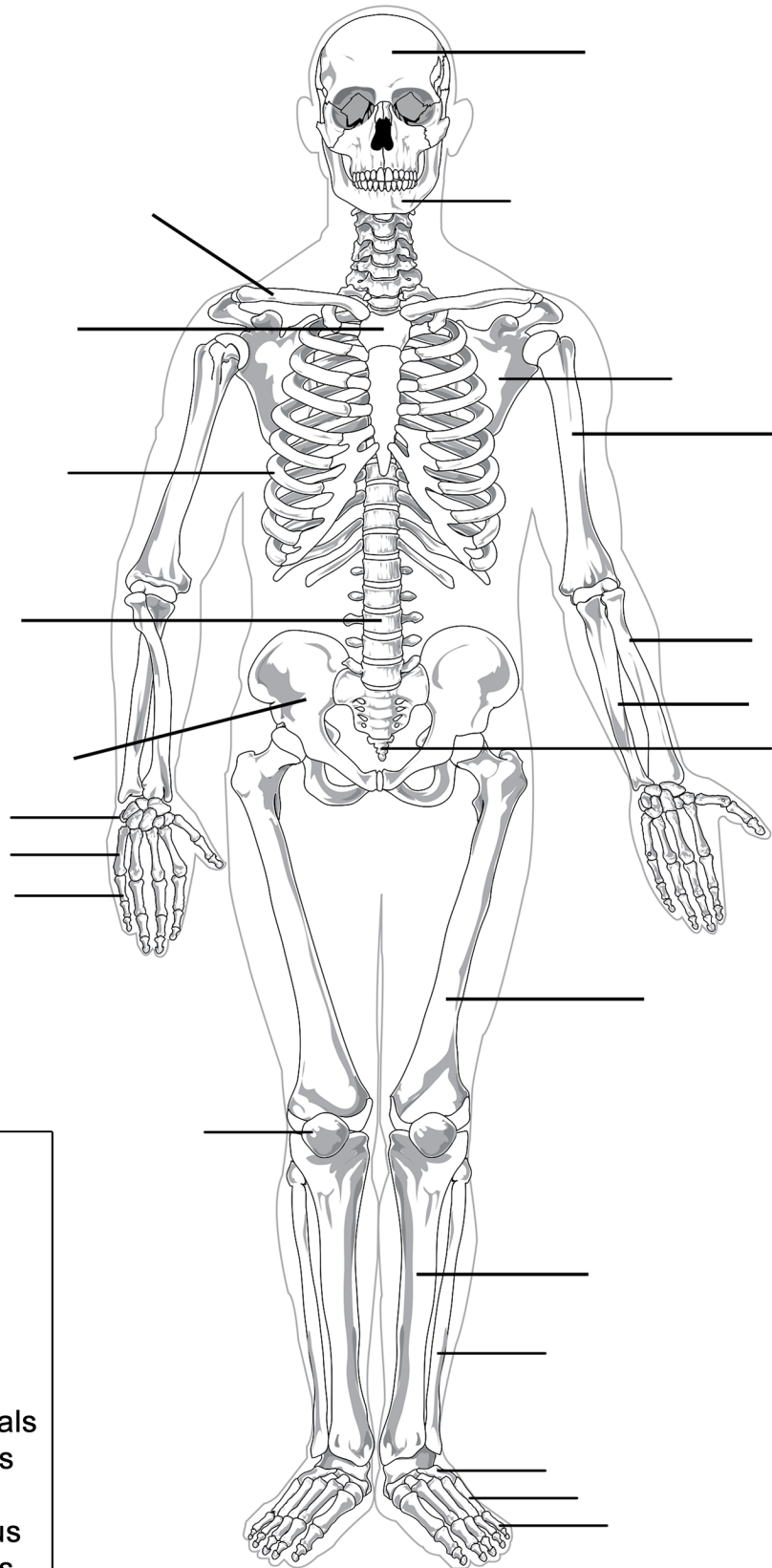

Label the skeleton:

- | | |
|----------|-------------|
| Clavicle | Ribs |
| Skull | Mandible |
| Radius | Scapula |
| Ulna | Sacrum |
| Humerus | Patella |
| Femur | Carpals |
| Tibia | Metacarpals |
| Fibula | Phalanges |
| Sternum | Tarsus |
| Spine | Metatarsus |
| Pelvis | Phalanges |

The **ULTIMATE** way to learn
about the body



+



=

